

# Asian Journal of Research in Surgery

Volume 7, Issue 2, Page 482-486, 2024; Article no.AJRS.126227

# Strangulated Trans Epiploic Hernia: A Rare Case Report and Review of Literature

Nassima Fakhiri <sup>a</sup>, El Kinani Siham <sup>a\*</sup>, Benzidane Kamal <sup>a</sup>, A. Ettaoussi <sup>a</sup>, K. Kamal <sup>a</sup>, A.Majd <sup>a</sup>, M. Bouali <sup>a</sup>, A. Elbakouri <sup>a</sup> and K. El Hattabi <sup>a</sup>

<sup>a</sup> Department of Visceral Surgery, University Hassan II, Faculty of Medicine and Pharmacy of Casablanca, CHU Ibn Rochd. University of Hassan II, Casablanca, Morocco.

### Authors' contributions

This work was carried out in collaboration among all authors. All authors read and approved the final manuscript.

### Article Information

DOI: https://doi.org/10.9734/ajrs/2024/v7i2248

Open Peer Review History:

This journal follows the Advanced Open Peer Review policy. Identity of the Reviewers, Editor(s) and additional Reviewers, peer review comments, different versions of the manuscript, comments of the editors, etc are available here:

https://www.sdiarticle5.com/review-history/126227

Case Report

Received: 28/09/2024 Accepted: 30/11/2024 Published: 06/12/2024

# **ABSTRACT**

Internal hernias are protrusions of the abdominal hollow viscera into an intraperitoneal orifice, but which remain within the abdominal cavity.

This does not include iatrogenic post-surgical forms, the most frequent of which are currently observed after orthotopic liver transplants and laparoscopic gastrojejunal shunts with Y-loop anastomosis. The different varieties of internal hernia are usually presented according to their relative frequency and anatomical location, according to the classification proposed by Welch in 1958 and used in most published works: Paraduodenal 50-55%, pericæcal 10-15% transmesenteric 8-10%, foramen of Winslow 6-10%, intersigmoid 4-8%, pelvic 6%, including broad ligament 4-5%.

\*Corresponding author: E-mail: siham.fmpc@gmail.com;

Cite as: Fakhiri, Nassima, El Kinani Siham, Benzidane Kamal, A. Ettaoussi, K. Kamal, A.Majd, M. Bouali, A. Elbakouri, and K. El Hattabi. 2024. "Strangulated Trans Epiploic Hernia: A Rare Case Report and Review of Literature". Asian Journal of Research in Surgery 7 (2):482-86. https://doi.org/10.9734/ajrs/2024/v7i2248.

We report the case of a 66-year-old patient, followed for diffuse interstitial lung disease at fibrosis stage for 4 years, diabetic on insulin for 20 years, hypertensive on amlodipine for 4 years.

Admitted to our department in an emergency setting for an occlusive syndrome, clinically the patient presented with a tympanic distended abdomen.

A CT scan revealed a gallbladder occlusion and surgical exploration revealed a transepilpoic internal hernia.

Keywords: Trans epiploic hernia; surgical exploration; abdominal herniation.

# 1. INTRODUCTION

"An internal abdominal herniation is protrusion of an abdominal organ through a normal or abnormal mesenteric or peritoneal aperture. Internal hernias can present as an acute bowel obstruction, usually with an ischemic component due to vascular strangulation, and account for 0.2% to 5.8% of small bowel obstructions published series" in " Abdominal hernias are common among patients with surgical diseases. The most common type, 75-77% " inquinal hernia. constitutes [4]. "Internal abdominal herniations can be either acquired through a trauma or surgical procedure (iatrogenic internal abdominal herniations) or constitutional or related to congenital peritoneal defects. Because internal abdominal herniations are rare, their diagnosis remains a challenge for both the clinician and the radiologist. Symptoms of internal abdominal herniations are nonspecific. Computed tomography (CT) is believed to facilitate the diagnosis of internal abdominal herniations" [5]. Internal hernia through transepiploic is a rare cause of intestinal obstruction. It is most often diagnosed intraoperatively[6,7]. This study presents a case of Strangulated trans epiploic hernia in an emergency setting.

# 2. CASE PRESENTATION

The patient was 66 years old, followed for diffuse interstitial lung disease at the fibrosis stage for 4 years, diabetic on insulin for 20 years, hypertensive on amlodipine for 4 years.

Admitted to our department in an emergency setting for an occlusive syndrome evolving 2 days prior to admission, associated with food vomiting.

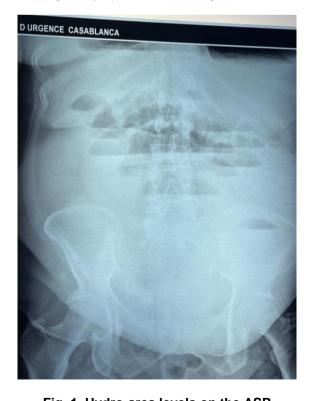

Fig. 1. Hydro-area levels on the ASP

Clinical examination showed a tympanic distended abdomen. Abdomen without preparation (ASP) showed water-area levels in the pelvis (Fig. 1).

On thoraco-abdomino-pelvic CT scan: mechanical bowel obstruction with a transitional level in the right flank at the level of the vertebral body of L4, with no sign of digestive distress (Fig. 2).

Intraoperative examination revealed a small peritoneal effusion of serous fluid, and a trans epiploic internal hernia with viable oelitic content and 3.5cm of upstream oelitic distension, with no sign of digestive distress. The rest of the epilotic apron was without anomaly (Figs. 3 and 4).

 The procedure involved reduction of a trans epiploic hernia with opening of the epilotic defect.

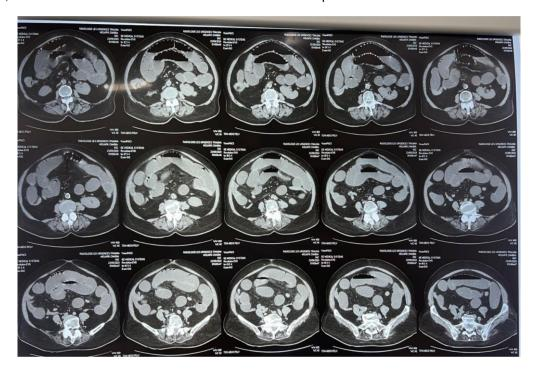

Fig. 2. Scannographic section with hydroaerobic distension and transitional level in the right flank

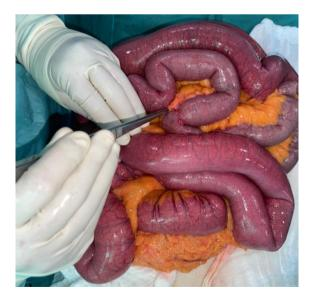

Fig. 3. Distended coves with transitional level

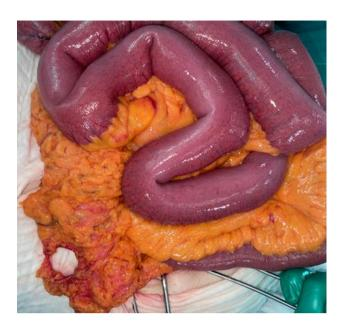

Fig. 4. The trans epiploic hernia orifice

# 3. DISCUSSION

Internal hernias are a rare cause of intestinal obstruction, representing about 0.5 to 5% of all causes. Internal hernias are rare, representing 0.5 to 5.8% of cases of intestinal obstruction; however, they are associated with mortality of up to 50% in certain series. trans epiploic hernia is the third most frequently occurring, representing 8% of internal hernias (5).

"True trans-omental hernias correspond to the incarceration of small intestines in an orifice generally located near the free edge of the greater omentum on the right side. They have no sac, and the distended loops are anteriorly located, with a point of convergence at a distance from the right iliac fossa, generally paramedian, retroumbilical. Incarcerated coves are most often of the small intestine, but the cecum and a dolichosigmoid may be associated. The characteristic feature is the medial and posterior displacement of the cecum and ascending colon, as the distended herniated loops develop in the right paracolic gutter. As in transmesenteric hernias, there is obviously no omental fat interposed between the distended loops and the abdominal wall "(6).

They should be distinguished from "iatrogenic" trans-mesenteric, transmesocolic or retroanastomotic internal hernias after surgery [8,9]. The clinical symptoms may be non-specific: they generally point to an acute small bowel obstruction epigastric pain [10]. Their diagnosis is usually made intraoperatively. However, with the development of medical imaging, in particular CT and MRI, preoperative diagnosis is now possible.

Therefore, "it is essential to appreciate the different varieties of internal hernias. Indeed, the diagnosis of a bowel obstruction by internal hernia implies a perfect knowledge of the anatomical varieties involved. Several anatomical forms of internal hernias have been reported. The delayed diagnosis can invoke necrosis which is a fatal complication" [11,12].

# 4. CONCLUSION

Any sudden-onset occlusive syndrome with dilated small intestines in a central position in the abdominal cavity should, in a subject with no history of surgery, even an elderly one, raise the possibility of a strangulated internal hernia.

Trans epiploic hernia is a rare but possible cause of acute bowel obstruction in adults. The presence of spontaneously reduced episodes of sub-occlusion can be an important argument for the diagnosis. Late diagnosis can lead to complications such as intestinal necrosis.

### **DISCLAIMER (ARTIFICIAL INTELLIGENCE)**

Author(s) hereby declare that NO generative AI technologies such as Large Language Models (ChatGPT, COPILOT, etc) and text-to-image

generators have been used during writing or editing of this manuscript.

### **CONSENT**

As per international standards or university standards, patient(s) written consent has been collected and preserved by the author(s).

# **ETHICAL APPROVAL**

As per international standards or university standards written ethical approval has been collected and preserved by the author(s).

### **COMPETING INTERESTS**

Authors have declared that no competing interests exist.

### REFERENCES

- Ghahremani GG. Abdominal and pelvic hernias. In: RM Gore, MS Levine. Textbook of gastrointestinal radiology, 2nd d. Philadelphia, Saunders. 2000;1993-2009.
- Welch CE. Hernia: intestinal obstruction. Chicago, Year Book Medical. 1958;239-268.
- 3. Meyers MA. Dynamic radiology of the abdomen: Normal and pathologic anatomy, 4th edn. Springer, New York; 1994.
- Mensah S, Maison POM, Kyei I, Adjei GA, Morna MT, Debrah S, Rahman GA. Evaluation of External Abdominal Wall Hernia Surgery in a Secondary Level Facility in Kumasi, Ghana. J. Adv. Med. Med. Res. 2020;32(11):1-7. [Accessed on :2024 Nov. 26] Available:https://journaljammr.com/index.p hp/JAMMR/article/view/3698
- Martin LC, Merkle EM, Thompson WM. Review of internal hernias: Radiographic and clinical findings. AJR Am J Roentgenol. 2006;186:703–717.

- Tarek Anis. Acute small bowel obstruction caused by trans epiploic hernia in a young man: A Case Report, Scholars Journal of Medical Case Reports.
  - DOI: 10.36347/sjmcr.2023.v11i05.059.
- 7. Abbasov A, Yanar HT. Incarcerated appendix epiploica in a right inguinal hernia sac. Turkish Journal of Trauma & Emergency Surgery. 2022;28 (12):1744.
- 8. Internal hernia through the omental foramen. Answer to the e-quid Epigastric pain with sudden onset"J. Cazejust, C. Lafont, M. Rayna, L. Aziz, A.C. Tourabi et Y. MenuDiagnostic and Interventional Imaging, 2013-06-01 Copyright © 2012 Éditions françaises de radiologie. 2012;94(6):663-666.
- 9. Mathieu D, Luciani A. Internal abdominal herniations. AJR Am J Roentgenol. 2004;183:397-404. Takeyama N, Gokan T, Ohgiya Y, Satoh S, Hashizume T, Hataya K. CT of internal hernias. Radiographics. 2005;25:997-1015.
- Fujita Anna, Takaya Junji, Takada Kohei, Ishihara Takayasu, Hamada Yoshinori, Harada Yoshiaki. Transmesenteric hernia: report of two patients with diagnostic emphasis on plain abdominal X-ray finding. Eur J Pediatr. 2003;162:147–9.
- Abdesslam Bouassria 1,2\*, Hicham El Bouhaddouti 1,2, Ouadii Mouaqit 1,2, El Bachir Benjelloun 1,2 , Abdelmalek Ousadden 1,2 , Khalid Ait Taleb1,2 . Acute small bowel obstruction caused by transmesenteric hernia strangulation in a young man: A case report. 1 School of medicine and pharmacy of Fez, Sidi Mohammed Ben Abdellah University, Fez, Morocco. 2 Department of surgery " A ", University Hospital Hassan IId, Fez, Morocco.
- 12. Inoue Y, Nakamura H, Mizumoto S, Akashi H. Lesser sac hernia through the gastrocolic ligament: CT diagnosis. Abdom Imaging. 1996;21:145-147.

**Disclaimer/Publisher's Note:** The statements, opinions and data contained in all publications are solely those of the individual author(s) and contributor(s) and not of the publisher and/or the editor(s). This publisher and/or the editor(s) disclaim responsibility for any injury to people or property resulting from any ideas, methods, instructions or products referred to in the content.

© Copyright (2024): Author(s). The licensee is the journal publisher. This is an Open Access article distributed under the terms of the Creative Commons Attribution License (http://creativecommons.org/licenses/by/4.0), which permits unrestricted use, distribution, and reproduction in any medium, provided the original work is properly cited.

Peer-review history:

The peer review history for this paper can be accessed here: https://www.sdiarticle5.com/review-history/126227